# **Review Articles**

# HIV infection associated with pulmonary Kaposi's sarcoma

Eugénio Teófilo,\* Pedro Figueiredo\*\*

#### Abstract

The recent emergence of the Kaposi Sarcoma (KS) epidemic, in current clinical practice, will result in rare clinical entities being more frequently found e.g. Pulmonary Kaposi's Sarcoma (PKS). Radiology has an important role to play in the evaluation of PKS scope. PKS aggressive expression has lead to the development of new treatments in a number of different areas (immunoregulatory,

hormonal and cytostatic). The new concepts about the probable origin of the disease might enable a prophylactic treatment for the immunodepressed infected with the AIDS virus.

Key words: human herpes virus 8, cytokines, oncogenesis, imageology, polychemotherapy.

#### Introduction

The initial description by Moritz Kaposi made reference to an indolent form of cutaneous neoplasm affecting elderly man. Subsequent identification of the African endemic form of this tumor in iatrogenic immunosuppressed patients has fuelled a great speculation regarding its origin.

The emergence, almost two decades ago, of an HIV infection pandemic has coincided with the emergence of a more aggressive clinical form, often involving other organs, causing considerable morbidity and mortality.<sup>1</sup>

Recent data regarding Kaposi´s sarcoma etiopathogenesis and the new available therapies may enable an improvement of what is so far a dark prognosis for the pulmonary form of such pathology.

#### Epidemiology and pathophysiology

Four forms of Kaposi's sarcoma are described, and then in order of appearance, can be classified in: classic, endemic, associated to immunosuppressing therapy and, lastly, the epidemic (*Table 1*). In all KS forms (excepted in those associated to immunosuppressing therapy) there is a marked predominance of the male gender. The affected populations in the

\*Resident to the Internal Medicine Supplementary Internship

Santo Antonio Capuchos Hospital, Lisbon

Received for publication on the 12th November 1997

first three forms led to the suspicion that hormonal factors, age and immunosuppression were important in the disease pathogenesis.

The classic form happens predominantly in elderly men, the endemic in young men apparently healthy (but also in children)<sup>2</sup> and associated to immunosuppressing therapy was seen initially in patients subject to kidney transplant, but it has also been observed in other diseases in need of immunosuppressing therapy, being recorded for the first time the withdrawal of such therapy.<sup>3,4</sup>

The epidemic form, associated to HIV, has emerged initially in homosexual men, being then raised the hypothesis that some recreational drugs (namely amyl nitrate) could be involved. The epidemiological analysis has led rapidly to the hypothesis of an infectious agent conveyed sexually and due to the immunosuppression induced by HIV, would lead to KS. <sup>5-14</sup>

In 1994, Chang et al. have isolated for the first time, DNA sequences in KS lesions of a new gamma-herpes virus, totally sequencing in the meantime, the human herpes virus 8 (HHV8).<sup>15</sup> This virus contains genes of products potentially important in oncogenesis as D cyclyne homologous, bcl2 and interleukin 6 (IL6); it is lymphotrophic and apart of KS it was associated to multicentre Castleman's disease and cavity lymphomas (at present called primary effusion lymphomas).<sup>16-26</sup>

Several authors have isolated HHV8 in the blood, sperm, saliva and prostatic secretions,<sup>26-33</sup> and prospective studies of some cohorts <sup>34,35</sup> have demonstrated that a previous infection with HHV8 was related with the subsequent incidence increase of KS (both in seropositive as in seronegative for HIV).<sup>36</sup>

<sup>\*\*</sup> Radiology Hospital Assistant

# TABLE I

# Clinic forms of Kaposi's Sarcoma: Epidemiology

	Age and gender	Associated virus	Visceral attainment	Evolution
Classic	Elderly men	HHV8	Rare	Indolent
Endemic	Young men	HHV8	Variable	Variable
latrogenic immunosuppression	Variable elderly	HHV8	Rare	Indolent
Epidemic	Young men	HHV8 and HIV	Common	Rapid

The current pathophysiologic model supports that KS associated with AIDS emerges through HIV direct and indirect action in a previously infected with HHV8, changing this way the natural evolution of such disease.<sup>37</sup>

The direct action is due to the product activity of the tat gene (TAT protein) inducing the proliferation of KS fusiform cells and IL6 production<sup>38,39</sup> (IL6 has autocrine action in KS cells) and it is linked to integrin receptors (important molecules of cellular adhesion). HIV indirect action is related with a decrease of immunologic surveillance that a decrease on CD4<sup>+</sup> brings with it, and with a deregulation of the cytokines pattern induced by HIV, with an increase on IL1, TNFa, IL6 and growth factors as bFGF (basic fibroblast growth factor).<sup>40</sup>

In summary, HHV8 infection is the starting stage which transforms the cells making them sensitive to TAT protein actions, and to high cytokines in HIV infection (IL1, IL6 and bFGF). These cells initial expansion would be oligoclonal, but subsequent mutations would lead to monoclonal expansion.<sup>41</sup>

# **Clinical aspects**

KS occurs in different degrees of immunosuppression in the HIV infection (*Table 2*), being however a diagnosis criteria in AIDS.

The endemic form (or African) shows different morphologic types, more or less homogenous, with a distinct biologic behaviour, what enabled its subdivision in nodular, florid, infiltrative and lymphade-nopathy (*Table 3*).

Several staging systems have been made, being the classification used at present the same as AIDS Clinical Trial Group (ACTG), which includes tumoral mass, immunologic condition and concomitant/ previous systemic disease (*Table 4*).

At present, there is a change proposal for CD4+

value of 200 to lower than 150, as a high risk marker <sup>42</sup> (to better reflect the cleavage between a good and bad prognosis).

The visceral involvement is a bad prognosis factor and when reaching the lung has a particularly bad prognosis. The frequency that lungs are affected changes according to different series from 6 to 32%. The assessment of such series has enabled to identify also other bad prognosis markers related more closely with the pulmonary form, as anemia and hypoxemia. The survival of this patient's group with KS is below one year.<sup>43,44</sup>

The diagnosis of pulmonary involvement<sup>45</sup> can be very difficult (only necropsis), as perhaps there are no cutaneous lesions and the patient may be asymptomatic. Most patients, however, present fever, cough, asthenia and dyspnea which can easily be mistaken with symptoms of an opportunistic infection (pneumocystosis and tuberculosis). Imageology has given an important contribution to the diagnosis suspicion through high resolution CT scan and NMR (see radiology aspects). The bronchofiberscope enables to visualize endobronchial images,46-47 but in cases where the infiltration is only in the parenchyma, the fluid returning from BAL positive cells for CD34 marker should be identified, or to carry out the HHV8 detection, being this positive in patients with pulmonary KS and even in patients that initially had no evidence of pulmonary involvement but who would present it at a later stage.48-50

Another available technique in this situation is to perform a serial lung scintigraphy (with galium<sup>67</sup> and thalium<sup>201</sup> and the result is the non-absorption of gallium, a strong thallium absorption, the opposite of the infectious pathology).<sup>51</sup>

Often the pulmonary expression is followed by pleural attainment, with serum-hematic pleural effusion or frankly hematic, where CD34<sup>+</sup> cells can be detected. <sup>52</sup>

# TABLE II

**HIV Infection Staging** 

Laboratorial C.	Clinical Categories		
CD4+	(A) Acute, asymptomatic or LPG infection	(B) Symptomatic not included in (A) or (C)	(C) Situations indicating AIDS
(1) > 500 /µL	A1	B1	
(2) 200-499 /µL	A2	B2	
(3) < 200 /µL			

# TABLE III

# Clinical presentation of the endemic form

	Awa/Oawalaw	Marchalanu	Christeliumaa	Fuclution
	Age/Gender	Morphology	Structures	Evolution
Nodular	Men	Skin	Skin	Indolent
	Young adults	Plaque/Node		
Vegetative	Men	Skin	Reaching the bone	Quick local
	Young adults	Vegetative Mass	frequent/	
Infiltrative	Men	Large plaques	Reaching the bone	Quick local
	Young adults		almost always	
Ganglionar	Youngsters	Generalized	Organ	Quick
	Children	adenopathies	involvement	(death in 3 years)
		w/skin lesion		

# tumor.53

PKS is characterized by the presence of poorly defined nodules, multiple and bilateral, with different dimensions (0.5 - 3 cm), <sup>53-57</sup> representing tumoral proliferation stretching to the lung parenchyma.<sup>53</sup> When these nodules are present, there are invariably perihilar opacities. <sup>53</sup>

From 16 to 63% of PKS patients present hilar or mediastinal adenopathies,<sup>53,54,56,57</sup> always associated to parenchymal changes (*Fig.* 3).<sup>57</sup> Of note, however, the hilum

# Radiologic aspects

Changes in the thorax radiogram reflect the cellular origin of the Pulmonary Kaposi's Sarcoma (PKS): the tumoral fusiform cells develop themselves from pluripotent cells or endothelial cells,53 proliferating in the pulmonary interstice with perilymphatic distribution, i.e., in the peribronchovascular axial interstitium.53 Therefore, PKS produces in the thorax radiogram bilateral linear opacities predominantly perihilar (Fig. 1), that in CT scans are translated by irregular thickening of peribronchovascular sheaths and thickening of bronchial walls (Fig. 2).53-57 The involvement of the peripheral interstitium by tumoral growth or by the resulting edema of central lymphatic obstruction, produces Kerley B lines in pulmonary basis, representing a thickening of the interlobular septa.53,56,57 With the tumoral growth can emerge a consolidation also a perihilar distribution, representing a confluent

evaluation, whether in the thorax radiogram whether in CT scan is very difficult or even impossible, due to the confluence of perihilar opacity, reason why image studies can underestimate the ganglionar involvement, which is often microscopic.<sup>53</sup>

Pleural effusion can also be seen in 15 to 75% in PKS patients, unilateral or more often bilateral,<sup>53-57</sup> usually associated to the presence of Kerley B lines and the perihilar linear opacities.<sup>53,54,56</sup>

Regarding the aspects in magnetic resonance, some authors<sup>58</sup> have seen that PKS lesions (parenchymal nodules and thickening of peribronchovascular sheath) presented hypersignal in pondered sequences in T1 capturing paramagnetic contrast (gadolinium i.v.) in a significant form in most cases, what can relate with the tumor angiomatous component, containing a number of dilated capillary. Worth of note, however, that due to problems related with artefacts created

# TABLE IV

# Kaposi's Sarcoma Staging (ACTG)

	Progression risk		
	Small	Big	
Tumoral mass		Edema and ulceration	
	Mucocutaneous	Oral extensive	
	Ganglionar	GI extensive	
		Other organs	
Immunity	CD4+ <>200 cell /µL	CD4+ <200 cell /µL	
	(> 150)	(< 150)	
Systemic disease	Without previous IO	With previous IO	
	Without B symptoms	With B symptoms	
	E. Karnofsky > 70	E. Karnofsky < 70	
		Other diseases (NHL, CNS)	

# TABLE V

# **Response criteria**

Featured elements:		
	Cutaneous disease	Pulmonary Kaposi's Sarcoma
Current	Number of lesions	Sum of two diameters product
	Lesions dimensions	of all lesions
	Morphology	Number of lesions
Proposed	Pain	
	Edema	
	Disfigurement	
	Visceral symptoms	
	Necrosis/ulceration	
Categories: total remission. Partial remission. Stable disease. Progression.		

by respiratory and cardiac movement with the lung magnetic susceptibility, CT scan shows in better detail changes in pulmonary KS. In T2 -weighted sequences, PKS lesions presented a marked reduction of the signal intensity, what is admitted to related with alveolar hemorrhage (hemosiderin deposition) or with the tumor fibrous component.<sup>58</sup> This way, MR aspects suggestive of PKS lesions are: hypersignal in T1, marked reduction in the signal intensity in T2 and a strong absorption of gadolinium i.v., mainly if these lesions present a peribronchovascular distribution.<sup>58</sup>

In terms of differential diagnosis, before an AIDS patient showing parenchymal changes (involvement of the axial and peripheral interstitium and parenchymal nodules) associated to hilar adenopathies and pleural effusion we should raise as diagnosis hypothesis PKS, pulmonary tuberculosis and lymphoma.<sup>53-54</sup>

Lymphoma usually does not involve symmetrically the pulmonary parenchyma , different from PKS, and usually, the presence of bigger nodules, well defined, is more evident that the interstitial compromise.<sup>53</sup> The presence of adenopathies and pleural effusion makes the Pneumocystis carinii pneumonia diagnosis less likely as they are rare manifestations of this nosologic entity.<sup>53-54</sup> Before an isolated pleural effusion, without parenchymal changes, PKS is not the first hypothesis to consider, with the most likely etiologies being tuberculosis and lymphoma.<sup>53</sup>

# Treatment

There are huge discrepancies in the results of different series using the same kind of therapy; such fact is due to the use of different criteria for therapeutic response. ACTG has created a scale where the response can be classified as total, partial, non-progression and progression. In this classification, are only involved objective criteria, as the number, dimension and aspects of lesions or edema (such classification is fundamentally applied to mucocutaneous KS; in the pulmonary form, the criteria are the same as for other solid tumors). However, it is discussed at present the inclusion of subjective criteria, which define the patient's quality of life and therefore, strictly related with morbi-

dity, being an improvement of pain associated to a certain kind of lesions, an improvement of the disfigurement degree that lesions cause to the patient, and in the PKS case, an improvement of symptoms as dyspnea and cough (*Table 5*).<sup>59</sup>

KS treatment includes the three responsible aspects for its pathophysiology: monoclonal proliferation, disruption of immunologic surveillance and deregulation of cytokines pattern. Local therapeutic or immunomodulation will not be approached.

Several compounds, potentially useful are being researched, most of them related with the control

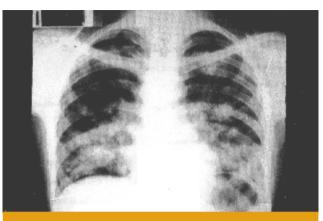

Pulmonary Kaposi's Sarcoma. Thorax radiogram: perihilar linear opacities associated to bilateral poorly defined parenchymal nodules.

# **FIG. 1**

of cytokines deregulation, including antisense oligonucleotides (viral vectors can be used), poliTAR (would capture TAT), several interleukins (IL12), anti-angiogenic agents (TNP 470) and hormones (bHCG subunit).<sup>60-63</sup>

*In vitro*, HHV8 sensitivity to antiviral agents has revealed ciclovir great efficacy (with much lower doses than those needed for the CMV treatment), moderate sensitivity to ganciclovir and foscarnet, and acyclovir resistance.<sup>64-66</sup> Such data raise the hypothesis of antiviral future use in virus carriers without KS, having, however sporadic reports of regression of KS cutaneous lesions in patients with HIV infection just with therapy with foscarnet.

The current therapy, available in the clinic practice, is restricted to cytostatic polychemotherapy and the attempt of reversing immunosuppression with anti-retroviral agents (there are also sporadic reports of regression with hormonal therapy - bHCG).

KS cases of cutaneous lesions remission have been described with the introduction of triple antiretroviral combination (including a protease inhibitor).<sup>67-69</sup>

Chemotherapy has been the most used modality in the treatment of KS visceral forms.<sup>70</sup> Until a while ago, the isolated agent inducing more responses was the etoposide; such situation has changed with the introduction of liposomal anthracyclyne, with a good toxicity profile. Conventional monochemotherapy is not indicated in PKS treatment. Only liposomal anthracyclines can be tried and, if not effective, should proceed to polychemotherapy. Some studies have

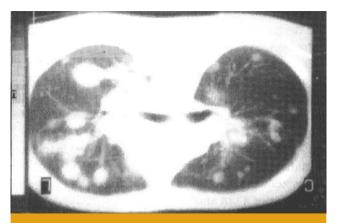

Pulmonary Kaposi's Sarcoma. Thoracic CT scan: thickening of peribronchovascular sheath, associated to multiple bilateral parenchymal nodules and hilar adenopathies.

# **FIG. 2**

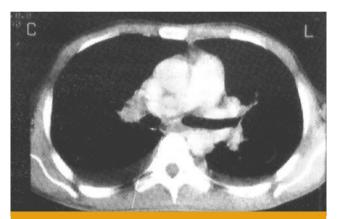

Pulmonary Kaposi's Sarcoma. Thoracic CT scan: subcarina adenopathies and bilateral hilar with pleural effusion of bilateral moderate volume, bulkier on the right.

# FIG. 3

compared daunorubicin and liposomal doxorubicin efficacy with and so far the standard therapy, the ABV (Adriamycin + bleomycin + vincristine) coming to the conclusion, that for some that efficacy would be similar, with lower toxicity (in certain studies, liposomal doxorubicin was more effective than ABV).

Our experience refers to eight KS cases with pulmonary involvement since 1993. Four of such patients have already passed away, two patients were not treated due to the clinical situation, one has refused polychemotherapy, having been treated with vincristine and interferon without any efficacy. From the most recent five cases (since 1995) we used liposomal daunorubicin in a polychemotherapy scheme (liposomal daunorubicin 40 mg/m<sup>2</sup> + bleomicyn 30mg in 18h perfusion and vincristine 2 mg), repeated every three weeks. One of such patients died (invasive aspergillosis).

Among the living patients, two were in C3 stage and the other two in C1, these last ones are black and one presented a generalized ganglionar disease (that in endemic form has a bad prognosis). C3 stage patients have suspended therapy at the end of six cycles, with a partial response of pulmonary and cutaneous lesions, starting then triple antiretroviral therapy, including ritonavir. The remaining two, also with partial responses, have started maintenance with liposomal daunorubicin every 2 weeks, keeping without evidence of cardiotoxicity. None of those patients has had evidence of a disease progression and in the two patients who suspended chemotherapy and started triple antiretroviral therapy, a progressive improvement of the cutaneous lesions color has been seen.

The patients clinical improvement who started therapy with protease inhibitor and have suspended chemotherapy is related with an improvement of immunity (starting CD4<sup>+</sup> < 50, at present > 100), as well as the viral load (reduction of 1.5-2  $\log_{10}$ ).

In our experience, the use of an anthracycline liposomal formulation (daunorubicin) associated with bleomycin and vincristine, has enabled to get partial responses in most patients, and no severe toxicity was recorded, namely hematologic or cardiac. The disease was kept stable over a two years period in patients with a bad prognosis.

#### Conclusion

A brief presentation of the recent and most relevant aspects of Kaposi's sarcoma etiology, as well as clinical and image aspects relevant in its pulmonary form was made. Lastly, the current available therapy was approached, illustrated with our short experience.

#### References

1. Thomas A, Peterman TA, Harold W. Jaffe, Valerie Beral Epidemiologic Clues to the Etiology of Kaposi's Sarcoma. AIDS 1993; 7: 605-611.

2. Kasolo FC, Mpabalwani E, Gompels UA. Infection With AIDS-Related Herpesvirus in Human Immunodeficiency Negative Infants and Endemic Childhood Kaposi's Sarcoma in Africa. J Gen Virol 1997; 78(Pt4): 847-855.

3. Alkan S, Karcher DS, Ortiz A et al. Human Herpesvirus-8/Kaposi's Sarcoma Associated Herpesvirus in Organ Transplant Patients With Immunossupression. Br J Haematol 1997; 96(2): 412-414.

4. Lesnoni la Parola I, Masini C, Nanni G et al. Kaposi's Sarcoma in Renal-Trans-

plant Recipients: Experience at the Catholic University in Rome 1988-1996. Dermatology 1997; 194(3): 229-233.

5. Dezube BJ. Clinical Presentation and Natural History of AIDS Related Kaposi's Sarcoma. Hematol Onc Clin 1996; 10 (5): 1023-1029.

6. Karp JE, Pluda M, Yarchoan R. AIDS-Related Kaposi's Sarcoma. Hematol Onc Clin 1996; 10 (5): 1031-1049.

7. Paul J. Veuglers, Steffanie A. Strathdee, John M. Kaldor et al. Associations of Age, Imunossupression and AIDS, Among Homosexual Men in the Tricontinental Seroconverter Study. J AIDS and Hum Retro 1997; 14(5): 435-441.

8. Hermans P, Lundgren J, Sommereijns B et al. Epidemiology of AIDS-Related Kaposi's Sarcoma in Europe over 10 Years. AIDS 1996; 10(8): 911-918.

9. Boshoff C, Weiss RA. Kaposi's sarcoma-associated herpesvirus. Cur Opin Infect Dis 1997; 10:26-31.

10. Biggar RJ, Rbakin CS. The Epidemiology of AIDS Related Neoplasms in Hematol Onc Clin 1996;10 (5): 997-1010.

11. Cooley TP, Hirschhorn LR, O'Keane JC. Kaposi's Sarcoma in Women With AIDS. AIDS 1996; 10(11): 1221-1226.

12. Diego Serraino, Silvia Franceschi, Luisino Dal Maso, Carlo La Vecchia. HIV Transmission and Kaposi's Sarcoma Among European Women. AIDS 1995; 9:971-973.

13. Grulich AE, Kaldor JM, Hendry O et al. Risk of Kaposi's Sarcoma and Oroanal Sexual Contact. Am J Epidemiol 1997; 145(8): 673-679.

14. Seilhean D, Lazarini F, Suarez S et al. Frequency of Kaposi's sarcoma in European AIDS patients who stayed in Africa. AIDS 1997; 11: 1401-1402.

15. Chang Y, Cesarman E, Pessin MS et al. Identification of Herpes-Like DNA Sequences in AIDS-Associated Kaposi's Sarcoma. Science 1994; 266:1865-1869.

16. Ethel Cesarman, Yuan Chang, Patrick S. Moore, et al. Kaposi's Sarcoma-Associated Herpesvirus-Like DNA Sequences in AIDS-Related Body-Cavity-Based Lymphomas. N Engl J Med 1995; 332: 1186-1191.

17. Karcher DS, Alkan S. Human Herpesvirus 8-Associated Body Cavity Based Lymphoma in Human Immunodeficiency Virus-Infected Patients: a Unique B-Cell Neoplasm. Hum Pathol 1997; 28(7): 801-808.

18. Cesarman E, Knowles DM. Kaposi's Sarcoma-Associated Herpesvirus a Lymphotropic Human Herpesvirus Associated with Kaposi's Sarcoma, Primary Effusion Lymphoma and Multicentric Castleman's Disease. Semin Diagn Pathol 1997; 14(1): 54-56.

19. Corbellino M, Poirel L, Bestitti G et al. Human Herpesvirus-8 in AIDS-Related and Unrelated Lymphomas. AIDS 1996; 10(5): 545-546.

20. Gaidano G, Pastore C, Gloghini A, et al. Distribution of Human Herpesvirus 8 Sequences Through the Spectrum of AIDS-Related Neoplasia. AIDS 1996; 10(9): 941-950.

21. Grandadam M, Dupin N, Calvez V et al. Exacerbation of Clinical Symptoms in Human Immunodeficiency Virus Type 1 Infected Patients With Multicentric Castleman's Disease are Associated With a High Increase in Kaposi's Sarcoma Herpesvirus DNA Load in Peripheral Blood Mononuclear Cells. J Infect Dis 1997; 175(5): 1198-1201.

22. Cesarman E, Knowles DM. Kaposi's Sarcoma-Associated Herpesvirus: aLymphotropic Human Herpesvirus Associated With Kaposi's Sarcoma, Primary Effusion Lymphoma and Multicentric Castleman's Disease. Semin Diagn Pathol 1997; 14(1): 54-66.

23. Karcher DS, Alkan S. Human Herpesvirus-8-Associated Body Cavity-Based Lymphoma in Human Immunodeficiency Virus-Infected Patients: a Unique B-Cell Neoplasm. Hum Pathol 1997; 28(7): 801-808.

24. DePond W, Said JW, Tasaka T et al. Kaposi's Sarcoma-Associated Herpesvirus and Human Herpesvirus 8 (KSHV/HHV8)-Associated Lymphoma of the Bowel. Report of Two Cases in HIV-Positive Men With Secondary Effusion Lymphomas. Am J Surg Pathol 1997; 21(6): 719-724.

25. Said JW, Tasaka T, de Vos S, Koefller HP. Kaposi's Sarcoma-Associated Herpesvirus / Human Herpesvirus Type 8 Encephalitis in HIV-Positive and Negative Individuals. AIDS 1997; 11(9): 1119-1122.

26. Detection of Antibodies Against Viral Capsid Proteins of Human Herpesvirus 8 in AIDS-Associated Kaposi's Sarcoma. Andre S, Schatz O, Bogner JR et al. J Mol Med 1997; 75(2): 145-152.

27. Koelle DM, Huang MG, Chandran B et al. Frequent Detection of Kaposi's,

Sarcoma-Associated Herpesvirus (Human Herpesvirus 8) DNA in Saliva of Human Immunodeficiency Virus-Infected Men: Clinical end Immunological Correlates. J Infect Dis 1997; 176(1): 94-102.

28. Smith MS, Bloomer C, Horvart R et al. Detection of Human Herpesvirus 8 DNA, in Kaposi's Sarcoma Lesions and Peripheral Blood of Human Immunodeficiency Virus-Positive Patients and Correlation with Serological Measurements. J Infect Dis 1997; 176(1): 84-93.

29. Rizzieri DA, Liu J, Miralles D, Traweek ST. Kaposi's Sarcoma-Associated Herpesvirus is Detected in Peripheral Blood Mononuclear Cells of HIV-Infected Homosexuals More Often Than in Heterosexuals. Cancer J Sci Am 1997; 3(3): 153-156.

30. Howard MR, Whitby D, Bahadur G, et al. Detection of Human Herpesvirus 8 DNA in Semen from HIV-Infected Individuals but Not from Healthy Semen Donors. AIDS 1997; 11(2): F15-F19.

31. Viviano E, Vitale F, Alejo F et al. Human Herpesvirus Type 8 DNA Sequence in Biological Samples of HIV-Positive and Negative Individuals in Sicily. AIDS 1997; 11(5): 607-612.

32. Davis Da, Humphrey RW, Newcomb FM et al. Detection of Serum Antibodies to Kaposi's Sarcoma-Associated Herpesvirus-specific Peptide. J Infect Dis 1997; 175(5): 1071-1079.

33. Webster-Cyriaque J, Edwards RH, Quinlivan EB, et al. Ebstein-Barr Virus and Human Herpesvirus 8 Prevalence in Human Immunodeficiency Virus-Associated Oral Mucosa Lesions. J Infect Dis 1997; 175(6): 1324-1332.

34. Kennedy MM, Lucas SB, Jones RR et al. HHV8 and Kaposi's Sarcoma: a Time Cohort Study. Mol Pathol 1997; 50(2): 96-100.

35. Moore PS, Kingsley LA, Holmberg SD et al. Kaposi's Sarcoma-Associated Herpesvirus Infection Prior to Onset of Kaposi's Sarcoma. AIDS 1996; 10(2): 175-180.

36. Patrick S. Moore, Yuan Chang. Detection of Herpes-Like DNA Sequences in Kaposi's Sarcoma in Patients With And Those Without HIV Infection. N Engl J Med 1995; 332:1181-1185.

37. Miles SA. Pathogenesis of AIDS-Related Kaposi's Sarcoma. Hematol Onc Clin 1996; 10 (5): 1011-1021.

38. Dourado I, Martinez-Maz O, Kishimoto T et al. Interleukin 6 and AIDS--Associated Kaposi's Sarcoma: a Nested Case Control Study Within the Multicenter AIDS Cohort Study. AIDS Res Hum Retroviruses 1997; 13(9): 781-788.

39. Ambrosino C, Ruocco MR, Chen X et al. HIV-1 Tat Induces the Expression of The Interleukin-6 (IL6) Gene by Binding to the IL6 Leader RNA and by Interacting With CAAT Enhancer-Binding Protein Beta (NF-IL6) Transcription Factors. J Biol Chem 1997; 272(23): 14883-14892.

40. Nakamura S, Murakami-Mori K, Rao N et al. Vascular Endothelial Growth Factor is a Potent Angiogenic Factor in AIDS-Associated Kaposi's Sarcoma--Derived Spindle Cells. J Immunol 1997; 158(10): 4992-5001.

41. Charles Rabkin, Sigfried Janz, Alex Lash et al. Monoclonal Origin of Multicentric Kaposi's Sarcoma Lesions. N Engl J Med 1997; 336:988-993.

42. Krown SE; Huang J, Testa M. Validation and Refinement of the ACTG Staging System-for AIDS Associated Kaposi's Sarcoma (KS). National AIDS Malignancy Conference (Abstract 19), 28-30 April 1997.

43. White DA. Pulmonary Complications of HIV-Associated Malignancies. Clin Chest Med 1996; 17(4): 755-761.

44. Pozniak AL, Latif AS, Neill P, et al. Pulmonary Kaposi's Sarcoma in Africa. Thorax 1992; 47(9): 730-733.

45. Mitchell DM, McCarty M, Fleming J, Moss FM. Bronchopulmonary Kaposi's Sarcoma in Patients With AIDS. Thorax 1992; 47(9): 726-729.

46. Huang L, Schnapp LM, Gruden JF et al. Presentation of AIDS-Related Pulmonary Kaposi's Sarcoma Diagnosed by Bronchoscopy. Am J Respir Crit Care Med 1996; 153(4): 1385-1390.

47. Gruden JF, Huang L, Webb WR et al. AIDS-Related Kaposi's Sarcoma of the Lung: Radiographic Findings and Staging System With Bronchoscopic Correlation. Radiology 1995; 195(2): 545-552.

48. Benfield TL, Dodt KK, Lundgren JD. Human Herpesvirus 8 DNA in Bronchoalveolar Lavage Samples from Patients with AIDS-Associated Kaposi's Sarcoma. Scand J Inf Dis 1997; 29(1): 13-16.

49. Cathomas G, Tamm M, McGandy CE et al. Detection of Herpesvirus-Like

DNA in the Bronchoalveolar Lavage Fluid of Patients With Pulmonary Kaposi's Sarcoma. Eur Respir J 1996; 9(8): 1743-1746.

50. Howard MR, Brink NS, Tedder RS, Miller RF. Detection of Hespesvirus--Like DNA in the Bronchoalveolar Lavage Fluid From HIV-Infected Patients With and Without Pulmonary Kaposi's Sarcoma. National AIDS Malignancy Conference [Abstract 18], 28-30 April 1997.

51. Lee VW, Fuller JD, O'Brien MJ et al. Pulmonary Kaposi's Sarcoma in Patients with AIDS: Scintigraphic Diagnosis with Thalium and Galium Scanning. Radiology 1991; 180: 409-412.

52. Yang Gc, Brooks JJ. Roberts S, Gupta PK. The Detection of Acquired Immunodeficiency Syndrome-Associated Kaposi Sarcoma Cells in Pleural Effusion by CD 34 Immunostatin. Cancer 1993; 72(7): 2260-2265.

53. Gruden JF, Huang L, Webb WR, Gamsu G, Hopwell PC, Sides DM. AIDS--related Kaposi Sarcoma of the Lung: Radiographic Findings and Staging System with Bronchoscopic Correlation. Radiology 1995; 195: 545-552.

54. Heitzman RE. Pulmonary Neoplastic and Lymphoproliferative Disease in AIDS: A Review. Radiology 1990; 177:347-351.

55. Lafeuillade A, Poizot-Martin I, Dhiver C, Giovannini M, Viallat JR, Quilichini R, Bouabdallah R, Gastaut JA. Maladie de Kaposi au cours du SIDA – Soixante-dix observations. La Presse Médicale 1991; 20 (3): 113-116.

56. Grenier Ph, Brauner M. Imagerie des manifestations thoraciques du SIDA in Bellin MF, Brunelle F, Grenier Ph, Martin N, Menu Y, Vildé JL, Imagerie du SIDA. Flammarion, Paris, 1991.

57. Murray JF, Goodman PC. HIV infection and AIDS: intrathoracic complications in Grainger RG, Allison DJ, Diagnostic Radiology. Churchill Livingstone, Edinburgh, 1992.

58. Khalil AM, Carette MF, Cadranel JL, Mayaud ChM, Akoun GM, Bigot JM. Magnetic resonance imaging findings in pulmonary Kaposi's sarcoma: a series of 10 cases. Eur Respir J 1994: 7: 1285-1289.

59. Feigal EG, von Roen J, Justice R et al. Kaposi's Sarcoma Response Criteria: Issues Identified by The National Cancer Institute, Food and Drug Administration, and the AIDS Malignancy Consortium. National AIDS Malignancy Conference (Abstract 24), 28-30 April 1997.

60. Albini A, Paglieri I, Orengo G et al. The b-core Fragment of Human Chorionic Gonadotrophin Inhibits Growth of Kaposi's Sarcoma Derived Cells and a New Immortalized Kaposi's Sarcoma Cell Line. AIDS 1997; 11(6): 713-722.

61. Bouscarat F Dazza MC, Maelchior JC, Bouvet E. Kaposi's Sarcoma and Sex Hormones. AIDS 1997; 11(5): 687-688.

62. Tirelli U, Tavio M, Giacca M, De Paoli P. Human Chorionic Gonadotropin in the Treatment of HIV-Related Kaposi's Sarcoma. AIDS 1997; 11(3): 387-388.

63. Lang ME, Lottersberger L, Roth B et al. Induction of apoptosis in Kaposi's sarcoma spindle cell cultures by the subunits of human chorionic gonadotropin. AIDS 1997; 11: 1333-1340.

64. Kedes DH, Ganem D. Sensitivity of Kaposi's Sarcoma-Associated Herpesvirus Replication to Antiviral Drugs. Implications for Potential Therapy. J Clin Invest 1997; 99(9): 2082-2086.

65. Medveczky MM, Horvarth E, Lund T, Medveczky PG. In vitro antiviral drug sensitivity of the Kaposi's sarcoma-associated herpesvirus. AIDS 1997; 11: 1327-1332.

66. Mocroft A, Youle M, Gazzard B et al. Anti-Herpesvirus Treatment and the Risk of Kaposi's Sarcoma in HIV Infection. AIDS 1996; 10(10): 1101-1106.

67. Connant MA, Opp KM, Poretz D, Milss RG. Reduction of Kaposi's Sarcoma Lesions Following Treatment of AIDS With Ritonavir. AIDS 1997; 11(10): 1300-1301.

68. Murphy M, Armstrong D, Sepkowitz KA et al. Regression of AIDS-Related Kaposi's Sarcoma Following Treatment with an HIV-1 Protease Inhibitor. AIDS 1997; 11(2): 261-262.

69. Routy JP, Urbaneck A, McLeod J, Thomas R. Significant Regression of Kaposi's Sarcoma Following Initiation of an Effective Antiretroviral Combination Treatment. National AIDS Malignancy Conference (Abstract 23) 28-30 April 1997.